

Pacing in patients with congenital heart disease: part 2

Khaled Albouaini, Archana Rao, David Ramsdale

Authors

Khaled Albouaini
Consultant Cardiologist

Royal Liverpool University
Hospital, Prescot Street,
Liverpool, L7 8XP

Archana Rao
Consultant Cardiologist

David Ramsdale
Consultant Cardiologist

Liverpool Heart and Chest
Hospital, Thomas Drive,
Liverpool, L14 3PE

Correspondence to:
Dr K Albouaini
(Albouaini@gmail.com)

Key words

congenital heart disease,
pacemaker implantation, pacing,
structural heart disease

doi: 10.5837/bjc/2013.31

Br J Cardiol 2013;20:(4)

We continue our series looking at pacing in patients with congenital heart disease. In the second article, we discuss the challenge of device implantation in patients with more complex congenital structural cardiac defects.

Introduction

In the previous article, we discussed those anomalies that are usually encountered by chance at, or just prior to, implantation: patent foramen ovale/atrial septal defect, Ebstein's anomaly and ventricular septal defect, and the potential problems that they may provide to the device implanter. In this and the next article, we will discuss the challenge of device implantation in patients with more complex congenital structural cardiac defects, which the operator should be aware of prior to device implantation. In this paper we include congenitally corrected L-transposition of great arteries (L-TGA), tetralogy of Fallot and tricuspid atresia/univentricular heart, and in the final article D-transposition of the great arteries and those cases where trans-SVC pacing is practically impossible.

Congenitally corrected L-transposition of great arteries

In this rare condition, a morphologic right atrium (RA) drains into a right-sided morphologic left ventricle (LV), which gives rise to the pulmonary artery (double atrioventricular and ventriculo-arterial discordance). The pulmonary venous blood enters the left atrium (LA) and then a left-sided right ventricle (RV), which functions as a systemic pumping chamber (**figure 1a**). In only 5% of the cases, L-TGA can be isolated (not associated with other congenital abnormality) and, therefore, asymptomatic until late adulthood. In the remaining 95% majority, it is associated with ventricular septal defect (VSD) (75%), sub/pulmonary stenosis (75%), or Ebstein-like anomaly of the tricuspid valve (75%).

Congenital atrioventricular block will occur in 25% of patients and require permanent pacing.¹ Implanting physicians should understand the anatomy of this

Figure 1a. Schematic representation of congenitally corrected transposition of the great arteries. (1) is the right-sided left ventricle while (2) is the left-sided right ventricle



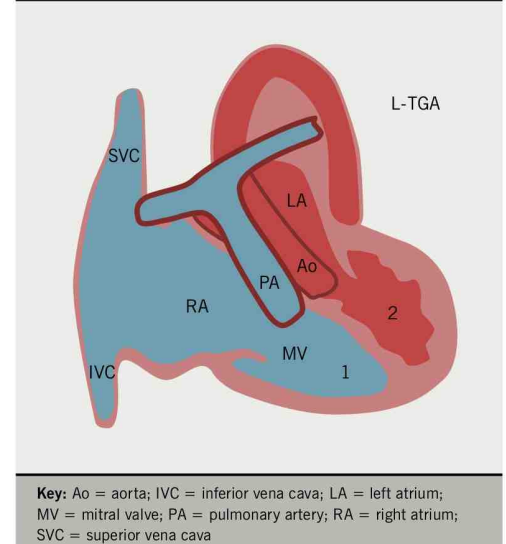

condition as ventricles lie side-by-side to each other rather than the RV being anterior to the LV in a normal heart. The septum is thus antero-posteriorly (AP) positioned rather than left to right. The atrial lead should position normally but the ventricular lead may pass inferiorly through the anatomic LV and the tip point vertically downwards (**figure 1b**). However, the lead tip may also point anteriorly or posteriorly, and may even point to the right on AP fluoroscopy. An intracardiac electrocardiogram (ECG) will confirm good endocardial contact. Active fixation leads are preferred because of the smaller trabeculae in the right-sided LV.

Tetralogy of Fallot

The four components of tetralogy of Fallot are: RV outflow obstruction, VSD, overriding of the aorta and RV hypertrophy. Patients with this anomaly who require permanent pacing or an implantable defibrillator (ICD) will usually have had a previous

Figure 1b. Postero-anterior and lateral chest X-ray in a patient with congenitally corrected transposition of the great arteries and evidence of multiple previous pacing system implants including an epicardial procedure (1). Two endocardial right ventricle (RV) leads with the tips pointing vertically downwards (2) with one right atrium (RA) lead with excessive redundancy (3)

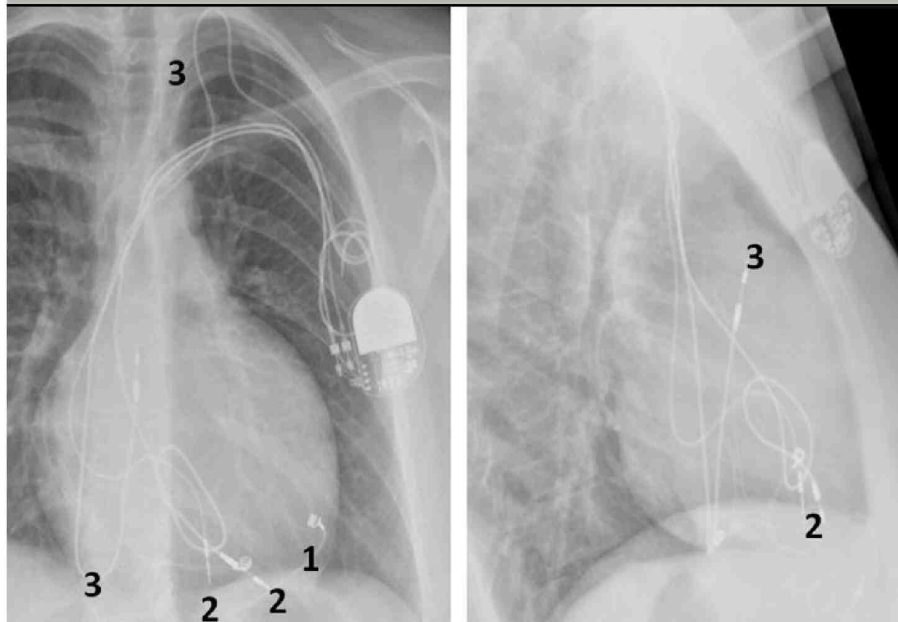

Figure 2. Following failure of the RV apical lead in this patient with Fallot's tetralogy, a second RV lead is actively fixed to the interventricular septum. The proximal end of the dysfunctional lead is capped and then fixed with a suture to the fascia over the pectoralis major



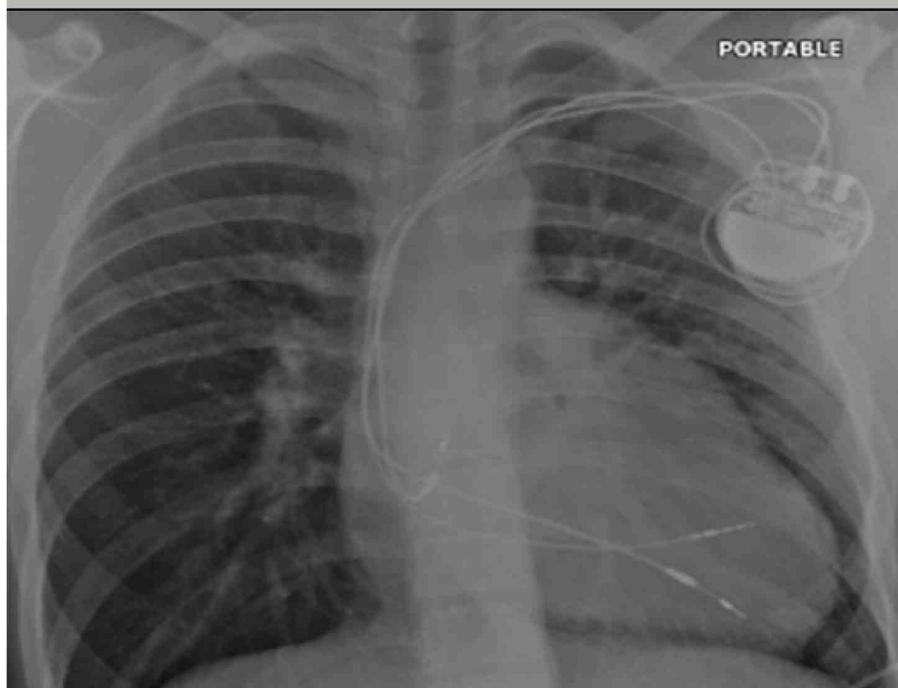

surgical procedure.² This would usually have been a preliminary systemic-pulmonary artery anastomosis as an infant. Waterston (ascending aorta–left pulmonary artery), Cooley (ascending aorta–right pulmonary artery), Potts (descending aorta–left pulmonary artery) or Blalock-Taussig (subclavian

Figure 3a. Total cavo-pulmonary anastomosis (the most recent form of modified Fontan operation) achieved via an extracardiac conduit made of Dacron graft (D) bypassing the right atrium. It connects the inferior vena cava (IVC) to right pulmonary artery (RPA) with the superior vena cava (SVC) anastomosed directly to the RPA. Endocardial access to both the right ventricle and the right atrium is not possible in such cases

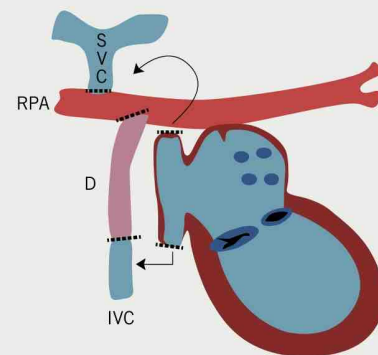

Figure 3b. Following a Fontan procedure, an active-fixation lead is placed in this dilated RA and connected to a pectorally placed generator to function as an atrial inhibited (AAI) system. In this case the systemic venous system is still connected to the right atrium

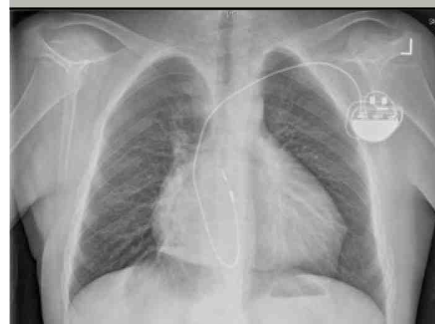

artery–pulmonary artery) shunt are the usual temporary procedures performed prior to a more definitive intracardiac repair when the individual gets older. Surgery usually consists of patch closure of the VSD and infundibular widening using a synthetic or pericardial patch up to or across the pulmonary valve annulus. Pulmonary regurgitation and a dilated RV, prosthetic material and myocardial fibrosis make endocardial lead placement difficult and active fixation leads should be preferred (**figure 2**). A left superior vena cava (SVC) draining into a large coronary sinus may co-exist in 10% of patients.

Tricuspid atresia/univentricular heart

In its classic form, tricuspid atresia is best described as the absence of the right atrioventricular (AV) connection. Consequently, there must be an atrial septal defect (ASD). There is usually hypoplasia of the morphological RV, which communicates to the dominant ventricle via a VSD. Surgery to separate and redirect venous blood flow involves the Fontan repair or one of its modifications. In the classic Fontan procedure (early 1970s), the ASD is closed and a direct right atrial–pulmonary artery anastomosis is created.^{3,4} Frequently, the ultimately elevated atrial pressures result in severe atrial dilatation, increase in wall thickening, sinus node dysfunction, and atrial arrhythmias. Variations of the Fontan repair include a number of procedures aimed at connecting the venous circulation to the pulmonary artery by directly connecting the venae cavae to the pulmonary artery either in two steps or in one (total cavo–pulmonary anastomosis, 1990s). The same can be achieved by using an intra-atrial or,

Figure 3c. Following a Fontan procedure, the large and dilated RA can be accessed to allow transvenous implantation of an atrial lead. If atrioventricular block is present then epicardial dual-chamber pacing may be more appropriate, although a hybrid procedure of endocardial RA and epicardial RV pacing may be possible. In this situation, tunnelling of one or other leads to the pectoral or abdominal sites will be necessary. This patient has two endocardial RV leads, one placed through the left SVC and one across the bridging venous connection with the right SVC



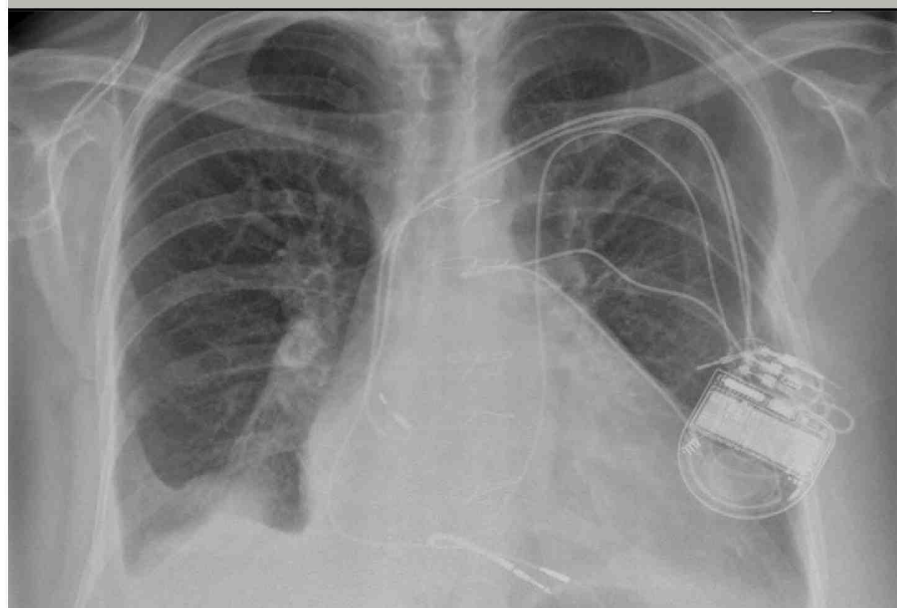

more recently, extra cardiac tunnel/conduit (**figure 3a**).

After the Fontan procedure (or variants) and patch closure of a VSD, atrial bradyarrhythmias and AV block are common and, therefore, pacing is indicated. Endocardial access to the RV is not possible due to the tricuspid atresia, while endocardial RA pacing is only possible if the SVC is not anastomosed to the pulmonary artery (**figure 3b**). Epicardial pacing is necessary in all other cases. A hybrid approach can be used in that the endocardial RA lead can be placed via the pectoral region and the

epicardial ventricular lead (usually from the LV) tunnelled to the pectoral pocket for pacemaker connection (**figure 3c**). Alternatively, the atrial lead can be extended and tunnelled to the anterior abdominal wall and the pacemaker buried behind the rectus sheath ●

Conflict of interest

None declared.

Editors' note

Part 1 of this article was published in the last issue *Br J Cardiol* 2013;20:117–20. It is also available online at www.bjcardio.co.uk.

References

1. Rutledge JM, Nihill MR, Fraser CD *et al.* Outcome of 121 patients with congenitally corrected transposition of the great arteries. *Pediatr Cardiol* 2002;23:137–45. <http://dx.doi.org/10.1007/s00246-001-0037-8>

2. Hokanson JS, Moller JH. Adults with tetralogy of Fallot: long-term follow-up. *Cardiol Rev* 1999;7:149–55. <http://dx.doi.org/10.1097/00045415-199905000-00012>

3. Gentles TL, Gauvreau K, Mayer JE Jr *et al.* Functional outcome after the Fontan operation: factors influencing late morbidity. *J Thorac Cardiovasc Surg* 1997;114:392–403. [http://dx.doi.org/10.1016/S0022-5223\(97\)70184-3](http://dx.doi.org/10.1016/S0022-5223(97)70184-3)

4. Gentles TL, Mayer JE Jr, Gauvreau K *et al.* Fontan operation in five hundred consecutive patients: factors influencing early and late outcome. *J Thorac Cardiovasc Surg* 1997;114:376–91. [http://dx.doi.org/10.1016/S0022-5223\(97\)70183-1](http://dx.doi.org/10.1016/S0022-5223(97)70183-1)